



Double Outlet Right Ventricle Infective Endocarditis: A Rare Combination and a Therapeutic Challenge

Joumana Elmasrioui ^{a*}, Youssef Islah ^a,
Mohammed Eljamili ^a, Saloua El Karimi ^a,
Mustapha Elhattaoui ^a, Oualid Benfaddoul ^b,
Mariem Ouali Idrissi ^b and Najat Cherif Idrissi El Ganouni ^b

^a Department of Cardiology, Mohammed VI University Hospital, Marrakesh, Morocco.

^b Department of Radiology, Mohammed VI University Hospital, Marrakesh, Morocco.

Authors' contributions

This work was carried out in collaboration among all authors. All authors read and approved the final manuscript.

Article Information

DOI: 10.9734/CA/2023/v12i4339

Open Peer Review History:

This journal follows the Advanced Open Peer Review policy. Identity of the Reviewers, Editor(s) and additional Reviewers, peer review comments, different versions of the manuscript, comments of the editors, etc are available here: <https://www.sdiarticle5.com/review-history/100436>

Case Report

Received: 18/03/2023

Accepted: 20/05/2023

Published: 26/05/2023

ABSTRACT

Infective endocarditis involving the right side of the heart occurs rarely and often involves the tricuspid valve. The isolated pulmonary valve infective endocarditis (IPVIE) is a less common condition that occurs in specific population. The double outlet right ventricle (DORV) is an unusual congenital heart disease. The association of DORV and IPVIE darkens the prognosis. We report two cases of the association of DORV and IPVIE. The transthoracic echocardiography (TTE) is the base to the diagnosis. Right sided infective endocarditis in the lack of a guided strategy remains a therapeutic challenge.

*Corresponding author: E-mail: j.elmasrioui@gmail.com;

Keywords: Double outlet right ventricle; infective endocarditis; isolated pulmonary valve infective endocarditis; pyopneumothorax; pulmonary embolism; empyema.

1. INTRODUCTION

Double outlet right ventricle (DORV) is an uncommon and complex congenital malformation with many anatomic variations and a poor prognosis [1,2]. The Infective endocarditis of the right side of the heart in its pulmonary form is even rarer with an incidence of 02% according to literature [3]. We report two rare cases of two patients with untreated DORV who survived until teenage years, but later developed isolated pulmonary valve infective endocarditis (IPVIE).

2. PRESENTATION OF CASES

2.1 Case Report 1

Our patient was an eighteen-year-old male who was diagnosed in childhood with DORV and atrioventricular heart block. He had not undergone corrective nor palliative surgery. He had initially a decreased effort tolerance in the past year. Two months prior to admission, he presented fever with an upper respiratory infection that was treated with poor medication compliance. The fever recurred two weeks after treatment with cough and shortness of breath. The patient was therefore put on antibiotics with no improvement. At his admission, the patient had deteriorated acutely. He presented with acute chest pain and breathlessness, cough with purulent sputum, fever, and asthenia. Following admission, he had a respiratory distress.

On examination, the patient was cyanosed. His blood pressure was 102/49 mmHg, his heart rate at 126 beat per minute and his respiratory rate at 46 breaths per minute. The lung examination found hyperresonance on percussion of the left side and bilateral decrease in vesicular murmur, interfering with cardiac auscultation. The patient had signs of right heart failure: edema of the lower limbs reaching the ankles and turgidity of the jugular veins. The patient had hepatosplenomegaly. No facial dysmorphism was noted.

Chest computed tomography (CT) scan of the patient revealed multiple empyema with left pyopneumothorax with purulent mediastinal collection and foci of pulmonary consolidation (Fig. 1) without signs of pulmonary embolism.

An urgent strategy of thoracic drainage was realized and 4500 mL of purulent liquid were collected in total.

Microbiology studies were done in conjunction with empiric synergic dual antibiotic: ceftriaxone 02g/day and gentamicine 3mg/kg/day while waiting for the antibiogram.

Biology tests found: microbiology of the purulent liquid: white blood cell (WBC) count of a 1000 cells/mm³ with neutrophils predominance, and revealed *Pseudomonas aeruginosa* resistant to ceftazidime.

Gene xpert was negative and no mycobacterium tuberculosis was found on the cultures.

The total WBC count was 26×10^3 cells/mm³ (90% neutrophils). C-reactive protein (CRP) level was 200 mg/L and erythrocyte sedimentation rate (ESR) was 76 mm/hr.

Two of the five sets of blood cultures were positive with *staphylococcus aureus* resistant to methicillin. Serology test were negatives.

Two-dimensional transthoracic echocardiography (TTE) showed DORV with large sub-aortic ventricular septal defect (VSD) and severe pulmonary stenosis, as well as Large vegetations, noted on the pulmonary valve measuring 27 mm × 19 mm, moderate mitral valve stenosis and a dilated post stenotic pulmonary artery, were associated with dilated unique right ventricle and hypoplastic left ventricle with preserved systolic function (Figs. 2, 3). This confirmed the diagnosis of an active infective endocarditis complicating a necrotizing pneumopathy.

Also, the antibiotic prescription was modified later in link with the antibiogram results and the patient has received a combination of ceftriaxone and gentamicine for fifteen days, followed by twenty-seven days of ceftriaxone. As a total of 42 days antibiotic regimen. The patient presented a clinical improvement with a dried drain, biological improvement: a decrease in CRP from 200 to 27 mg/L, a WBC count of 6.58×10^3 cells/mm³ and a stationary cardiac lesion with declining in size of the pulmonary vegetation. The chest CT scan control showed a marked decline of empyema and no pneumothorax and a decline of

pulmonary condensation foci. We decided the ablation of the thoracic drain and to continue 10 days regimen of fluoroquinolone: levofloxacin. Surgery was suggested to the patient after full recovery of the infection. Unfortunately, the patient was lost of sight during the covid and post covid period and consulted later for an intolerance to effort. The TTE showed an aspect of enormous residual vegetation of the pulmonary valve with a dilatation of the pulmonary artery. A bidirectional Glenn procedure was proposed to our patient after an updated chest CT scan.

2.2 Case Report 2

Our second case is about a twenty-seven-year-old non consanguineous man with a history of sudden death in sibling, who was diagnosed in childhood with DORV. He had not undergone corrective or palliative surgery. He

presented to the emergency for poly-arthralgia, palpitations, breathlessness, asthenia, and fever.

At his admission the physical examination found. A blood pressure at 115/58 mmHg, irregular heart rate at 145 beats per minute, a respiratory rate at 26 breaths per minute, SpO₂ at 89%, temperature at 38.7°C. The cardiac auscultation found wheel radius systolic murmur examination. No signs of right nor left heart failure. The patient had hepatosplenomegaly. No facial dysmorphism was noted.

Two-dimensional TTE showed DORV with large sub-aortic ventricular septal defect (VSD) and severe pulmonary stenosis, as well as large vegetations on the pulmonary valve measuring 20 mm × 17 mm, resulting into a severe pulmonary regurgitation and stenosis, and a dilated post stenotic pulmonary artery,

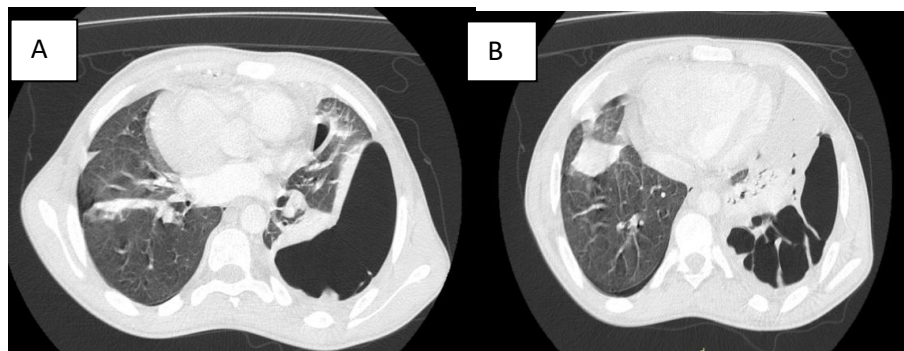

Fig. 1. (A)+(B) Chest CT scan images of pulmonary empyema and markedly enlarged right side heart

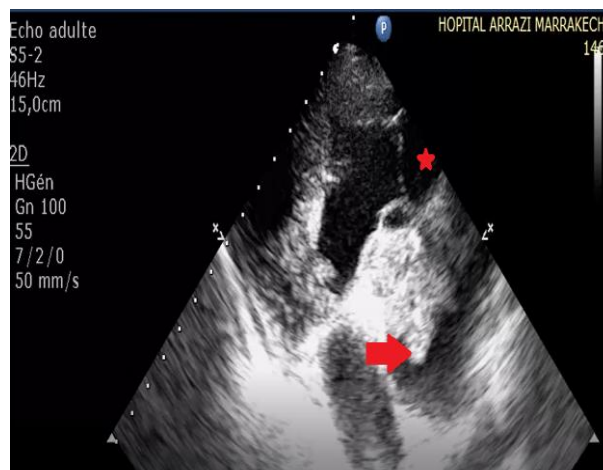

Fig. 2. A 05-chamber view of echocardiography showing: Red arrow: image of pulmonary artery and huge pulmonary valve vegetation; red star: both the aorta and pulmonary artery are emerging from the right ventricle.

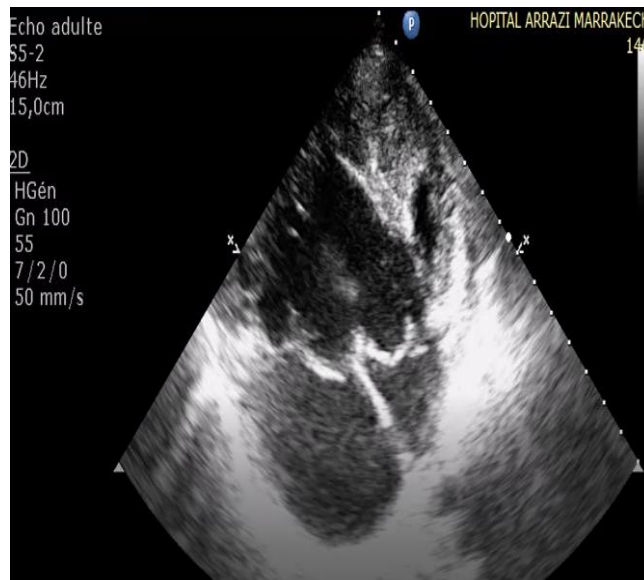

Fig. 3. A 4-chamber view of echocardiography showing: a unique right ventricle with a large ventricular septal defect measuring 27 mm and hypoplastic left ventricle



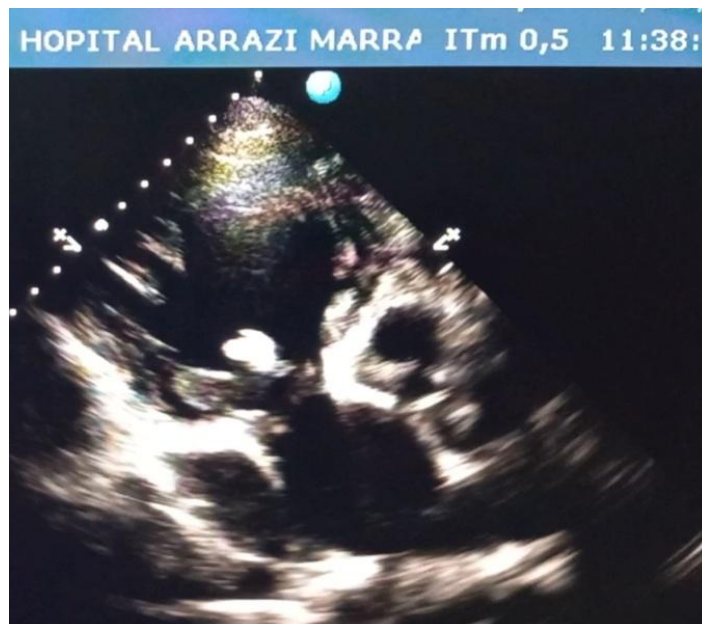

Fig. 4. Echocardiography of 05 chamber view showing: white star: image of dilated pulmonary artery and pulmonary valve vegetation, and both the aorta and pulmonary artery are emerging from the right ventricle

were associated with dilated unique right ventricle and hypoplastic left ventricle with preserved systolic function (Figs. 4, 5). Electrocardiogram showed atrial fibrillation.

Microbiology studies were done in conjunction with empiric synergic dual antibiotic: ceftriaxone 02g/day and gentamicine 3mg/kg /day; while waiting for the antibiogram.

Two of the three sets of blood cultures were positive of *Staphylococcus aureus*.

The total WBC count was $10 \times 10^9/L$ (90% neutrophils), CRP level was 60 mg/L and erythrocyte sedimentation rate was 56 mm/hr.

Proteinuria was negative and no embolic events were noted.

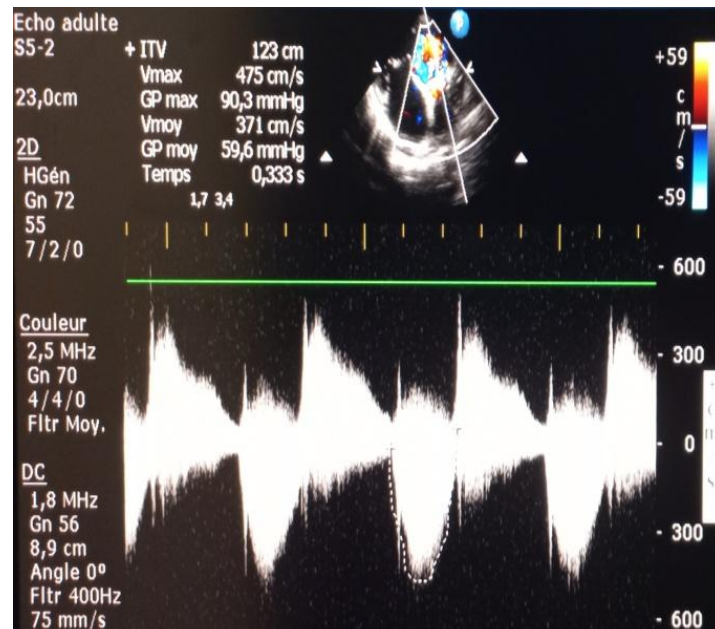

Fig. 5. Echocardiography of continuous Doppler on pulmonary artery image of a severe valvular pulmonary stenosis gradient max 90.3 mmHg and severe pulmonary regurgitation

This confirmed the diagnosis of an active infective endocarditis.

Under the antibiotic regimen the patient presented a clinical improvement with no fever over 15 days and also a biological improvement: a CRP level decrease from 60 to 24 mg/L and WBC count at $7.506 \cdot 10^3$ cells/mm³. The patient is still in follow-up and surgery is to be planned after.

3. DISCUSSION

DORV is a congenital cardiovascular malformation in which both great arteries arise entirely or predominantly from the right ventricle [4]. DORV is a rare condition with poor prognosis. DORV as congenital heart disease is considered a risk factor of right sided infective endocarditis [5]. PVIE is an uncommon condition with an incidence of 02% of right sided infective endocarditis. The survival of the patients presenting with DORV at one month age is around 25% and only few patients reach adulthood [6]. Association of both entities darkens the prognosis [7].

Patients present typically with a respiratory distress and pulmonary embolism septic or cruric in PIVE. However, due to the large VSD in DORV, systemic embolic events might occur especially cerebral stroke with severe life-threatening complications [2,8]. As a result, the

invasiveness of right sided infective endocarditis lies in the other clinical pictures that a patient may present: septic shock, obstructive shock compromising the hemodynamics of the patient with a massive pulmonary embolism [9]. The diagnosis is based on Duke's criteria. However, the microbiology profile of right sided infective endocarditis is different from the left sided endocarditis with a predominance of *staphylococcus aureus* in 90% and an increasing prevalence of *pseudomonas aeruginosa* with fungal microorganisms to be associated to a higher mortality, and that is related to our cases [10].

In all infective endocarditis, the antibiotic regimen is compulsory, must be dual to triple antibiotic therapy, bactericide and synergic, initially empiric but later adapted to the antibiogram [5].

There is a gap in the management of infective endocarditis of the right heart, particularly the pulmonary valve, in the guidelines compared to the left sided endocarditis. However, in the recent literature, indications of surgery were established and we cite: persistent bacteremia for more than 07 days despite adequate antibiotic as recurrent pulmonary embolism with or without right heart failure on the tricuspid valve, an enormous vegetation > 20mm, right heart failure secondary to a severe regurgitation and abscess [10].

The surgery in a simpler case would focus on the vegetation removal debridement of the valve and a repair or bioprotheses of the pulmonary valve. Other authors would suggest percutaneous angio-aspiration of the vegetation prior to surgery, in order to reduce the embolic events. Metanalysis concluded to the safety and efficiency of the AngioVac devices, but the use of the technique must be determined on a case-by-case basis, in the collaboration of a heart team [11].

The association of an advanced not corrected DORV till adulthood with IPVIE in our case added more complexity to the surgery decision. As in our cases, the patients present with severe cyanosis with decreased pulmonary blood flow, the bidirectional Glenn shunt seems to be an option for our patient as described in the European Society of Cardiology (ESC) guidelines of congenital heart disease [5].

The emphasis of the new guidelines from the American Heart Association (AHA), and European society of congenital heart disease focused on the maintenance of oral and cutaneous hygiene and prophylactic antibiotics especially in cyanotic congenital heart disease in procedures with infectious risks, as it is believed that this group is at high risk of developing infective endocarditis. Moreover, the majority of infective endocarditis cases could be avoided in special population when hygiene measurements are respected [5,12].

4. CONCLUSION

The combination of IPVIE and untreated DORV surviving till teenage years or adulthood is a real therapeutic challenge with a dark prognosis. The current international guidelines do not go into enough details on this subject. The management is guided by experience and collegial decisions of heart teams within cardiology centers. The morality of our reports is to activate the detection and treatment of children with congenital heart disease during childhood and also to promote prevention of endocarditis by simple but life-saving and inexpensive measures.

CONSENT

As per international standard or university standard, patient(s) written consent has been collected and preserved by the author(s).

ETHICAL APPROVAL

As per international standard or university standard written ethical approval has been collected and preserved by the author(s).

COMPETING INTERESTS

Authors have declared that no competing interests exist.

REFERENCES

1. Pang, Kun-Jing, et al. Echocardiographic classification and surgical approaches to double-outlet right ventricle for great arteries arising almost exclusively from the right ventricle. *Texas Heart Institute Journal*. 2017;44.4:245-251.
2. Lee, Chin Hwee, Teo LL, Hia CP. Double outlet right ventricle with infective endocarditis. *Singapore Med J*. 2012;53.8:e176-e178.
3. Samaroo-Campbell, Jevon, et al. Isolated pulmonic valve endocarditis. *The American Journal of Case Reports*. 2019;20:151.
4. World Health Organization. ICD-11 Beta Draft (Mortality and Morbidity Statistics): double outlet right ventricle. Accessed March 4, 2017.
5. Helmut Baumgartner et al. ESC Scientific Document Group, 2020 ESC Guidelines for the management of adult congenital heart disease: The Task Force for the management of adult congenital heart disease of the European Society of Cardiology (ESC). Endorsed by: Association for European Paediatric and Congenital Cardiology (AEPC), International Society for Adult Congenital Heart Disease (ISACHD). *European Heart Journal*. 7 February 2021;42(6): 563–645.
6. Gregor Gierlinger, Eva Sames-Dolzer, Michaela Kreuzer, Roland Mair, Andreas Zierer, Rudolf Mair. Surgical therapy of infective endocarditis following interventional or surgical pulmonary valve replacement. *European Journal of Cardio-Thoracic Surgery*. 2021;59(6):June:1322–1328.
DOI:<https://doi.org/10.1093/ejcts/ezab086>
7. Sheokand S, Manoj Kumar R, Jain D, Sikka P. Repeated pregnancies in uncorrected double outlet right ventricle: a rare occurrence. *Cardiology in the Young*. 2021;1–3.
DOI:10.1017/s1047951121000949

- DOI:<https://doi.org/10.1093/eurheartj/ehaa554>
8. Ranjith MP, Rajesh KF, Rajesh G. Isolated pulmonary valve endocarditis: A case reporty and review of literature.
 9. Hussain ST, Shrestha NK, Witten J, Gordon SM, Houghtaling PL, Tingleff J, et al. Rarity of invasiveness in right-sided infective endocarditis. *J Thorac Cardiovasc Surg.* 2018;155:54-61.e1.
 10. Shmueli, Hezzy, et al. Right-sided infective endocarditis 2020: challenges and updates in diagnosis and treatment. *Journal of the American Heart Association.* 2020;9.15: e017293.
 11. Mhanna, Mohammed, et al. AngioVac for vegetation debulking in right-sided infective endocarditis: a systematic review and meta-analysis. *Current Problems in Cardiology.* 2022; 101353.
 12. Murphy, David J, et al. Guidelines in review: Comparison of ESC and AHA guidance for the diagnosis and management of infective endocarditis in adults. *Journal of Nuclear Cardiology.* 2019;26:303-308.

© 2023 Elmasrioui et al.; This is an Open Access article distributed under the terms of the Creative Commons Attribution License (<http://creativecommons.org/licenses/by/4.0>), which permits unrestricted use, distribution, and reproduction in any medium, provided the original work is properly cited.

Peer-review history:
The peer review history for this paper can be accessed here:
<https://www.sdiarticle5.com/review-history/100436>